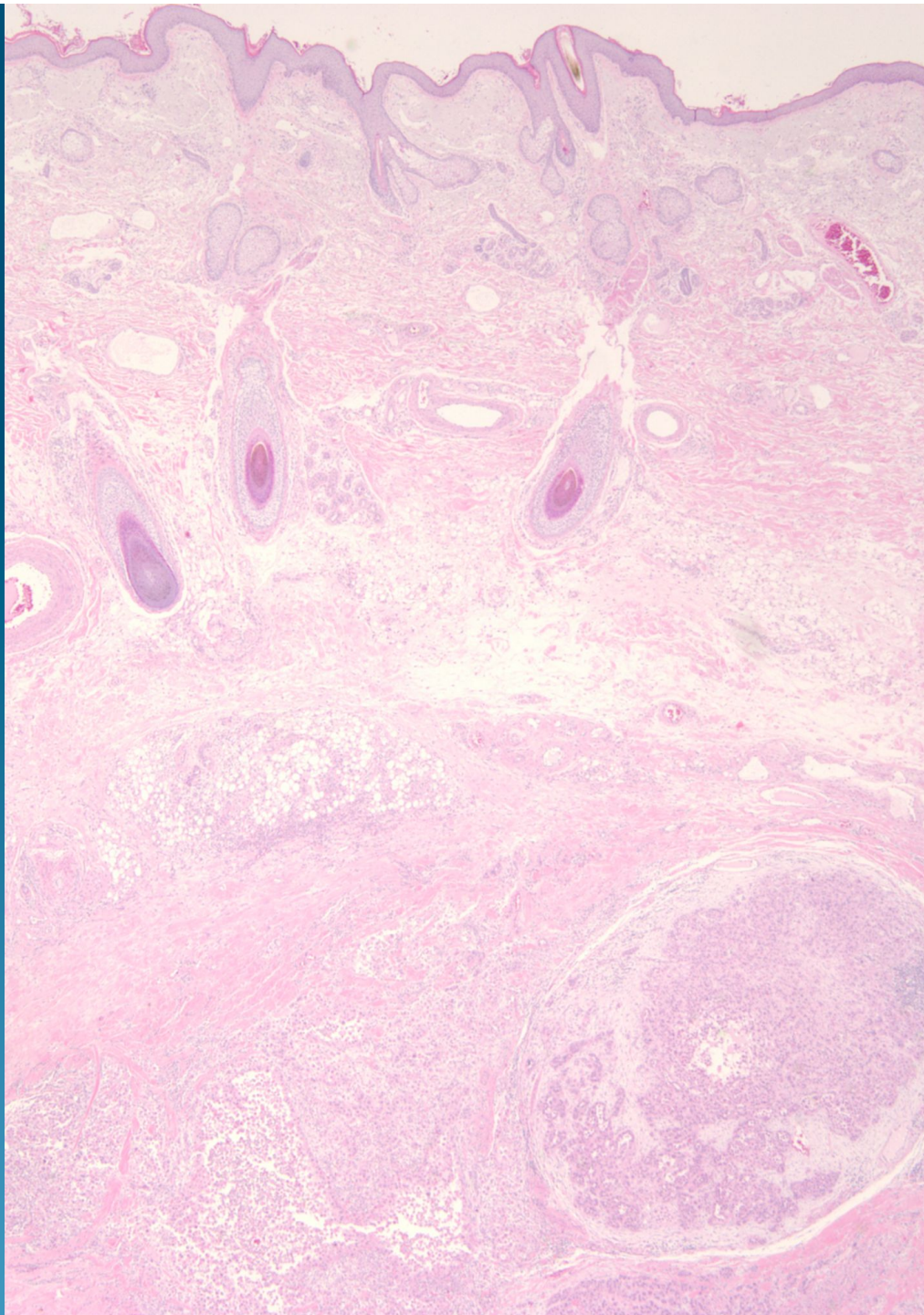
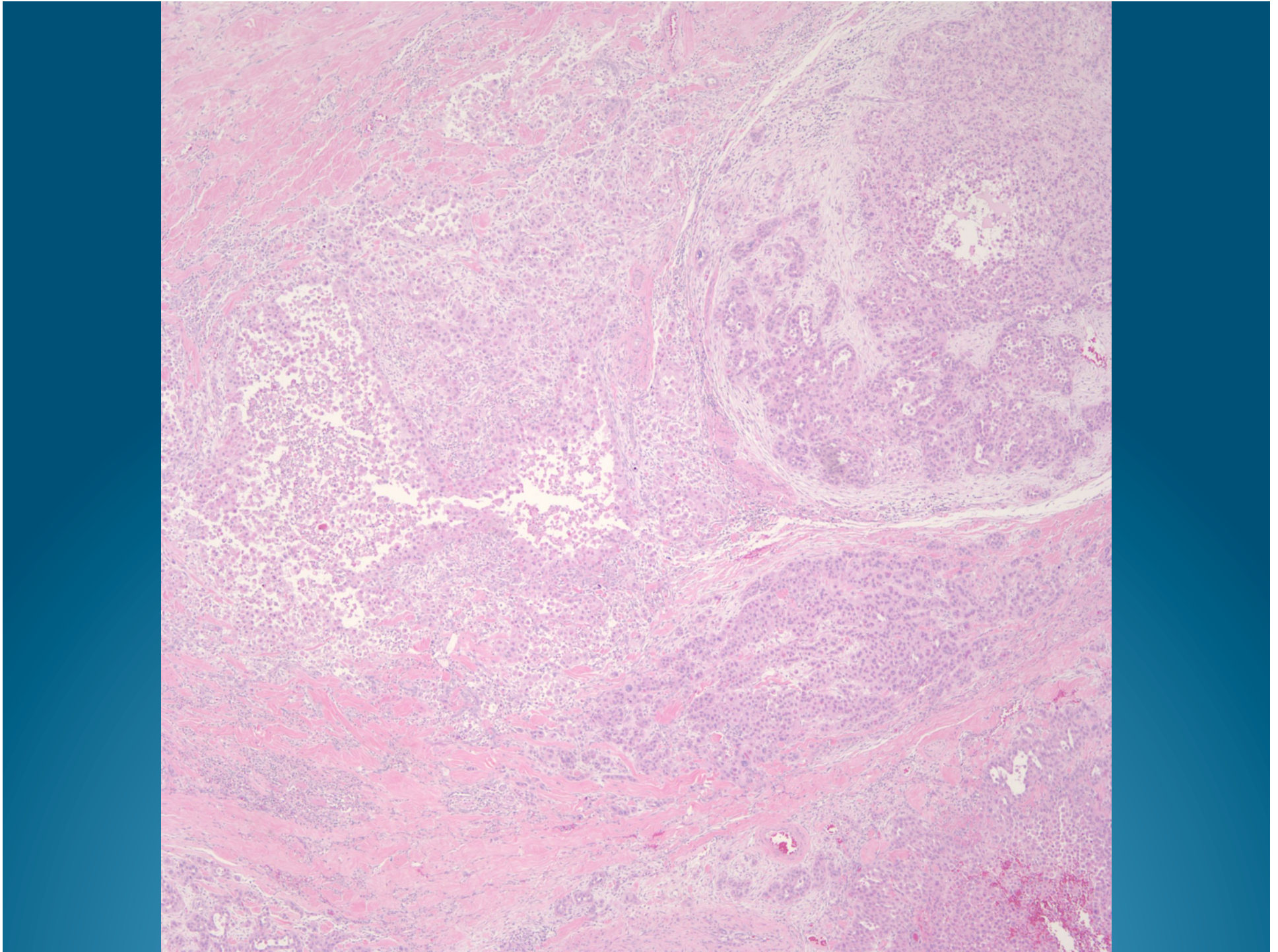
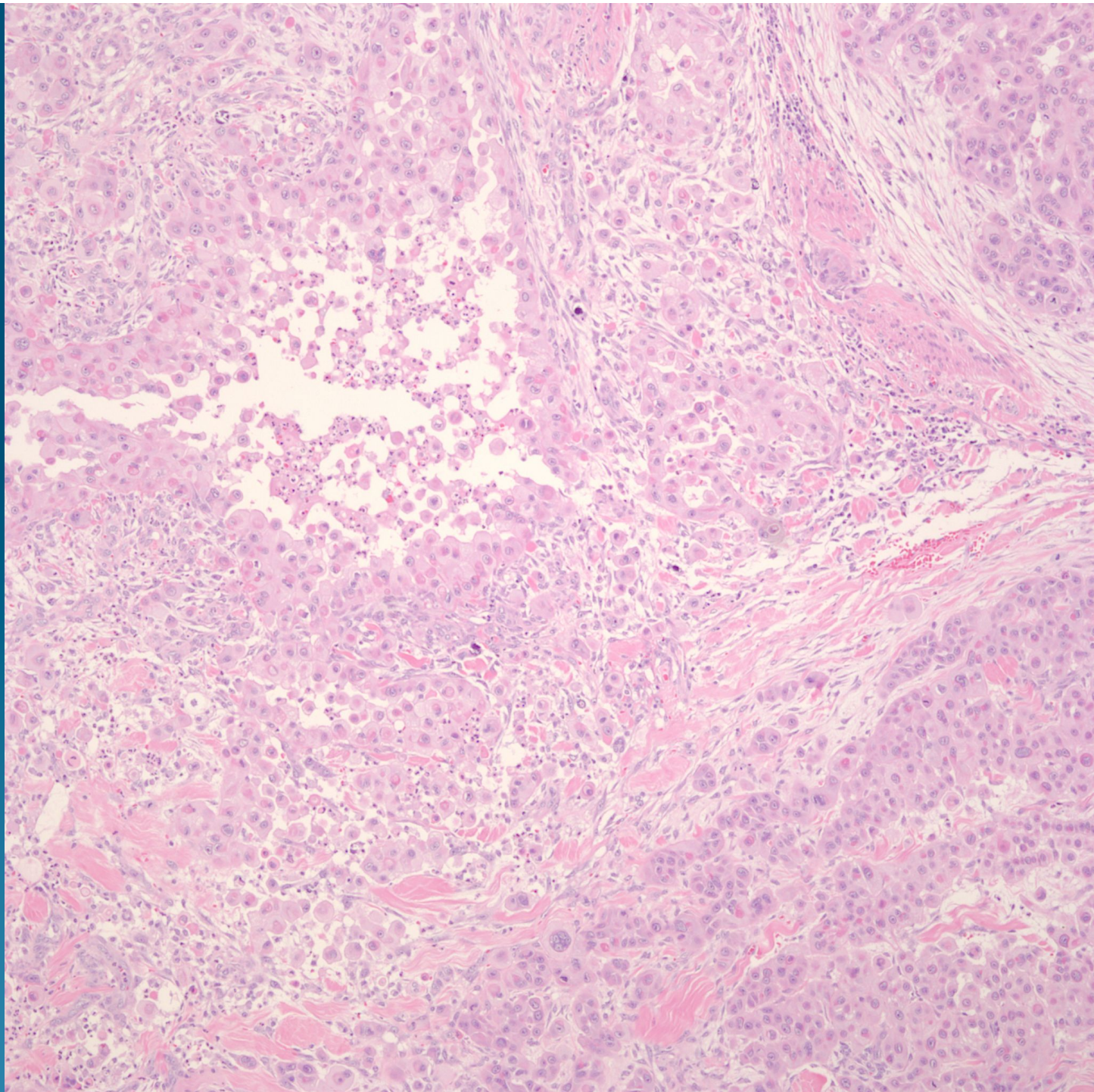
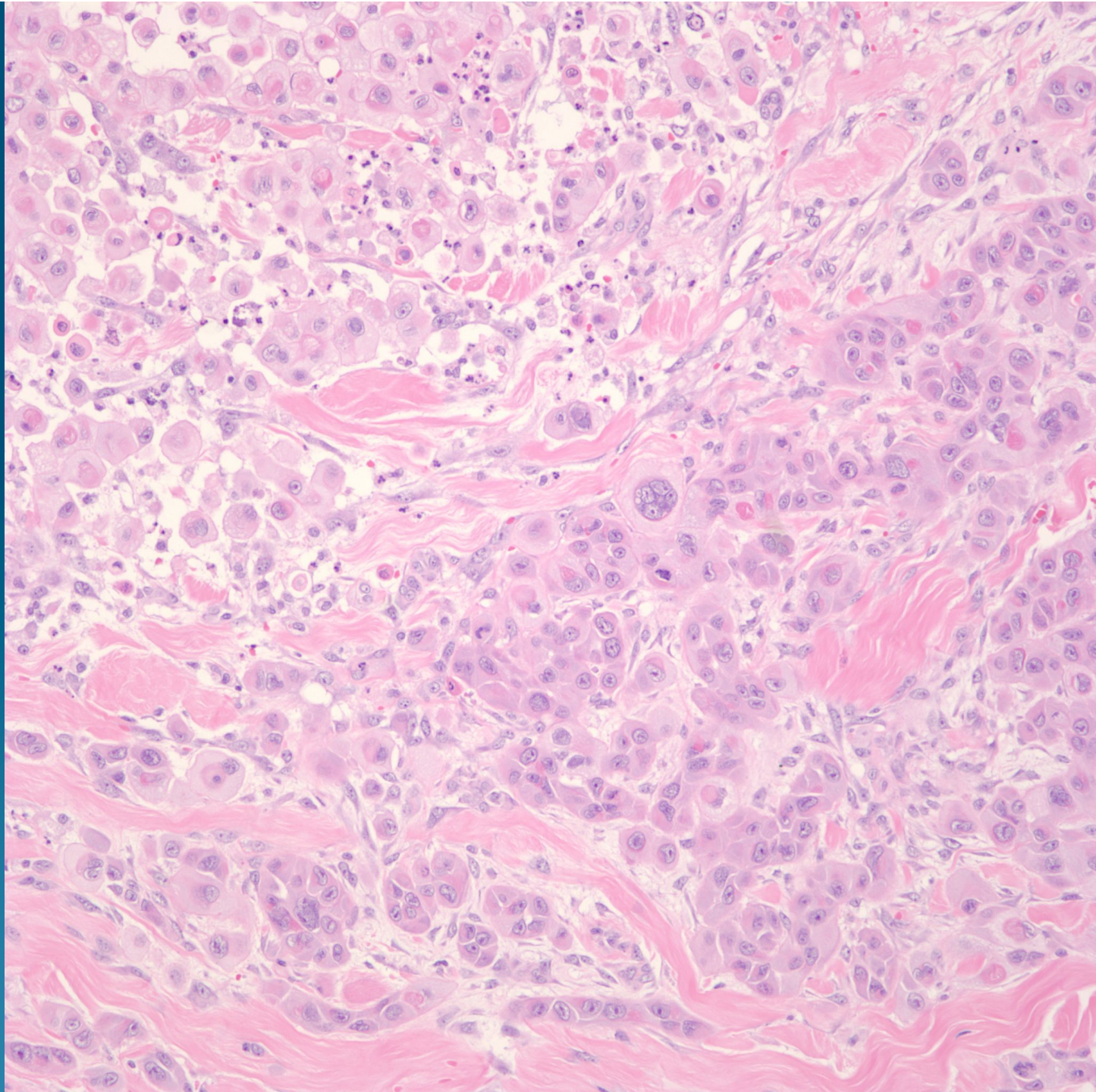
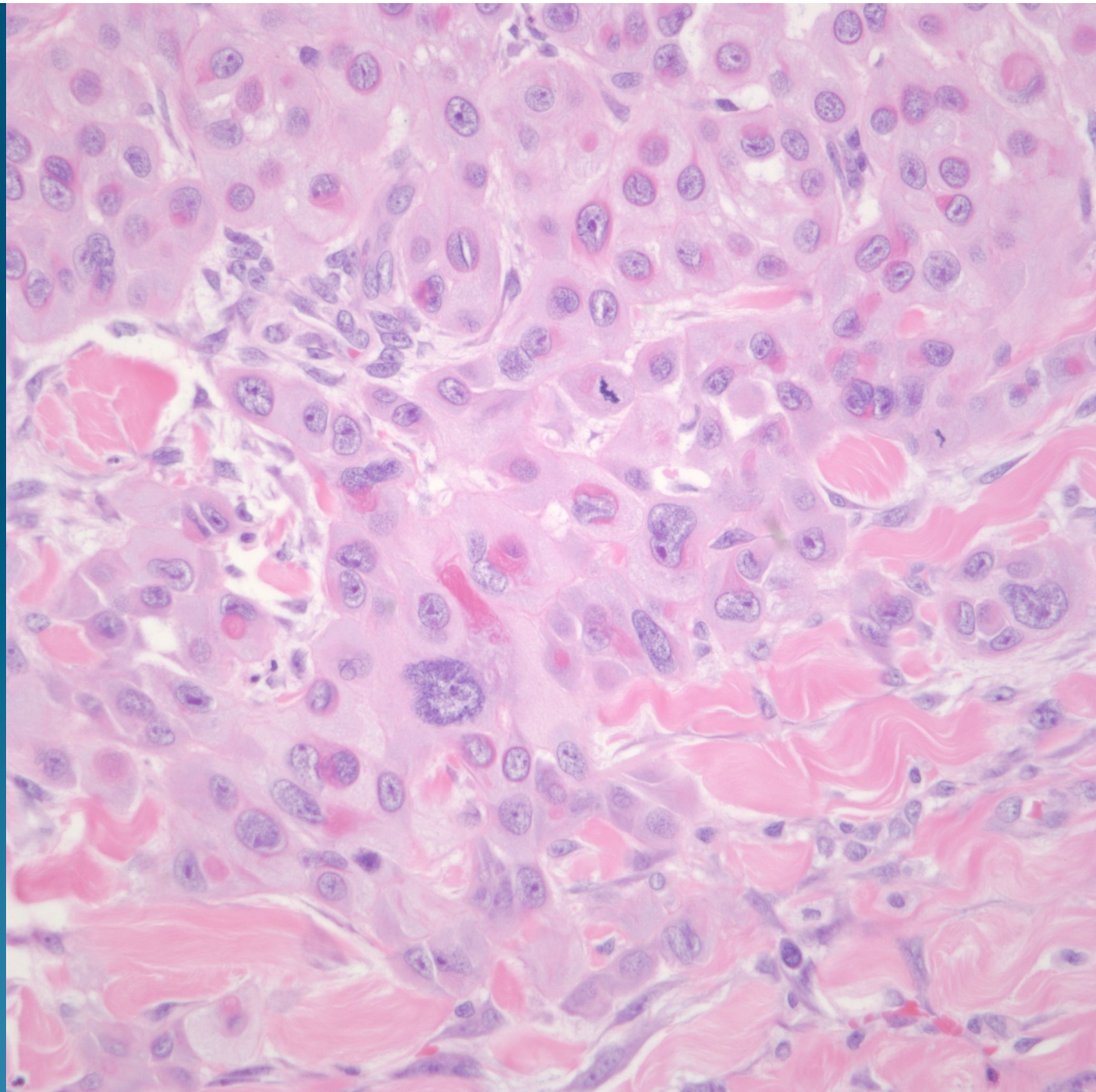


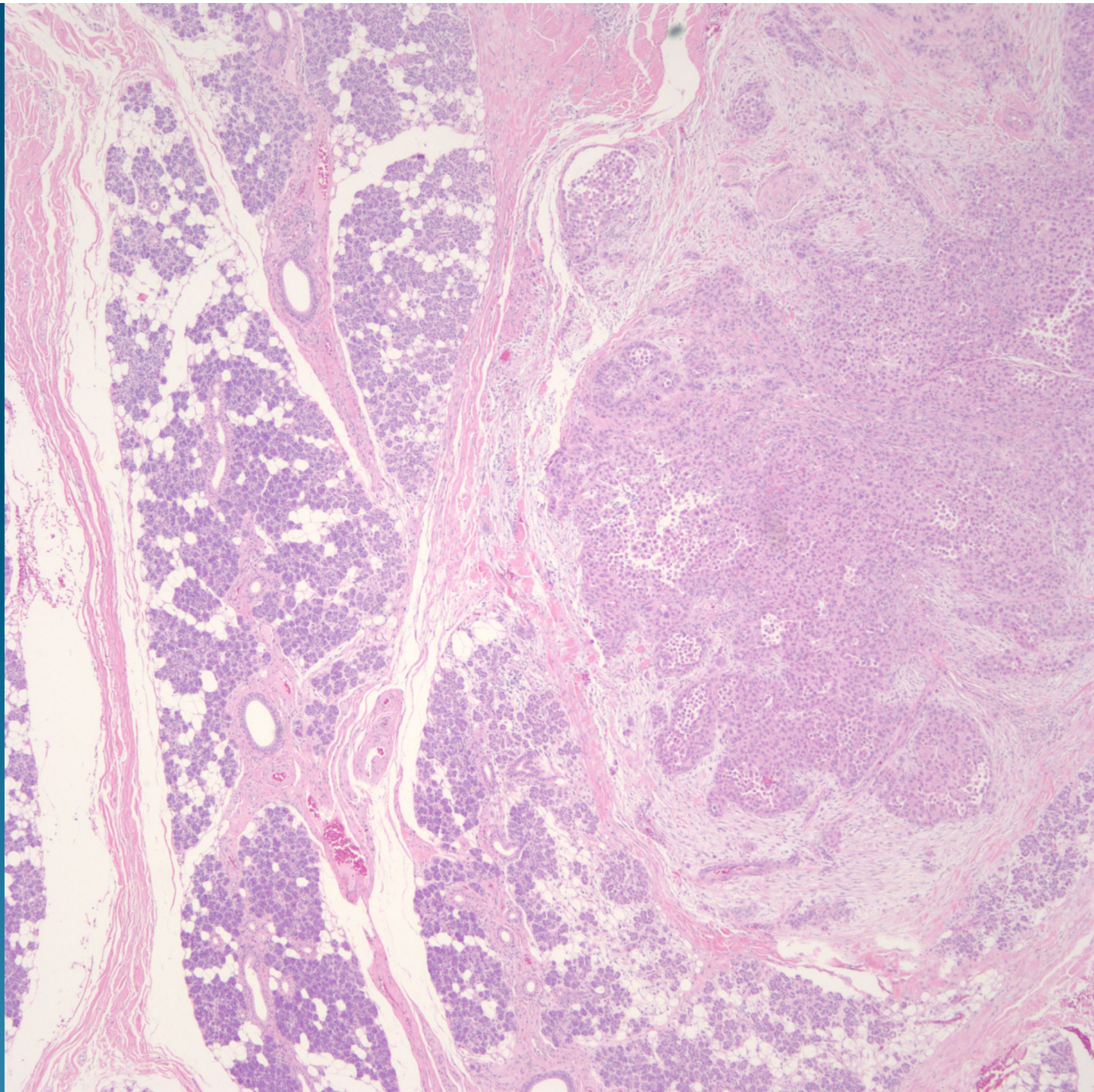


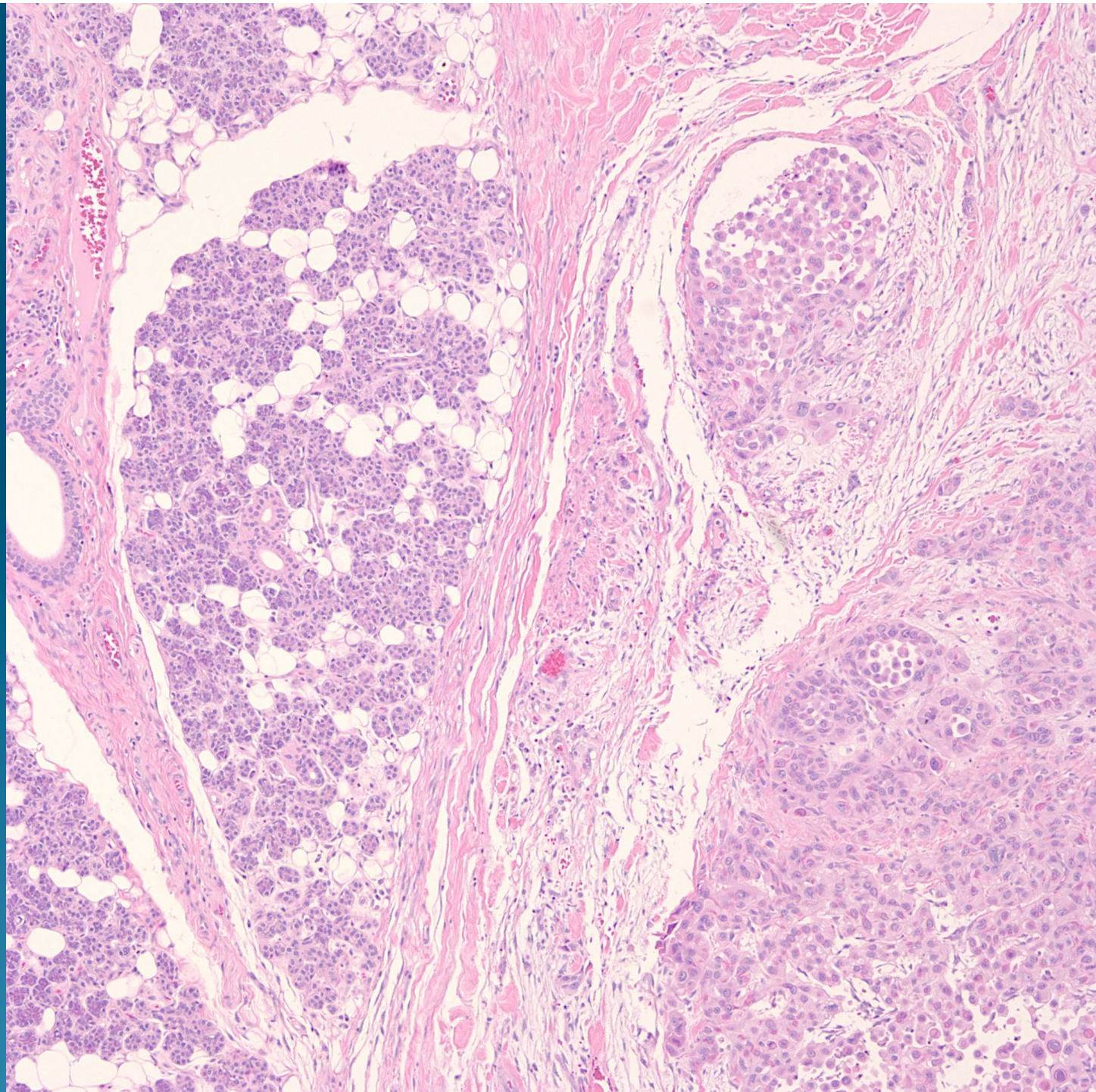


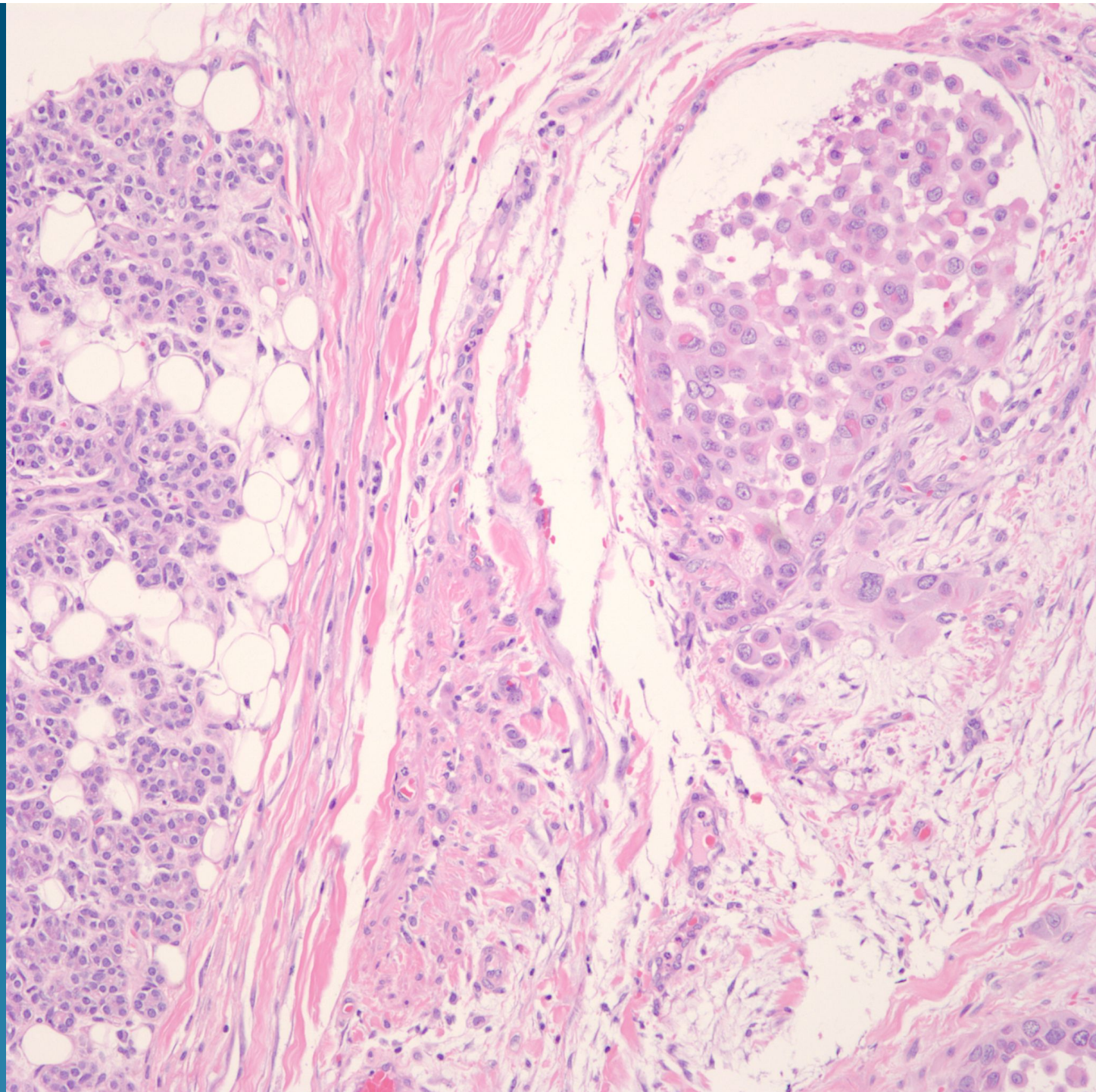


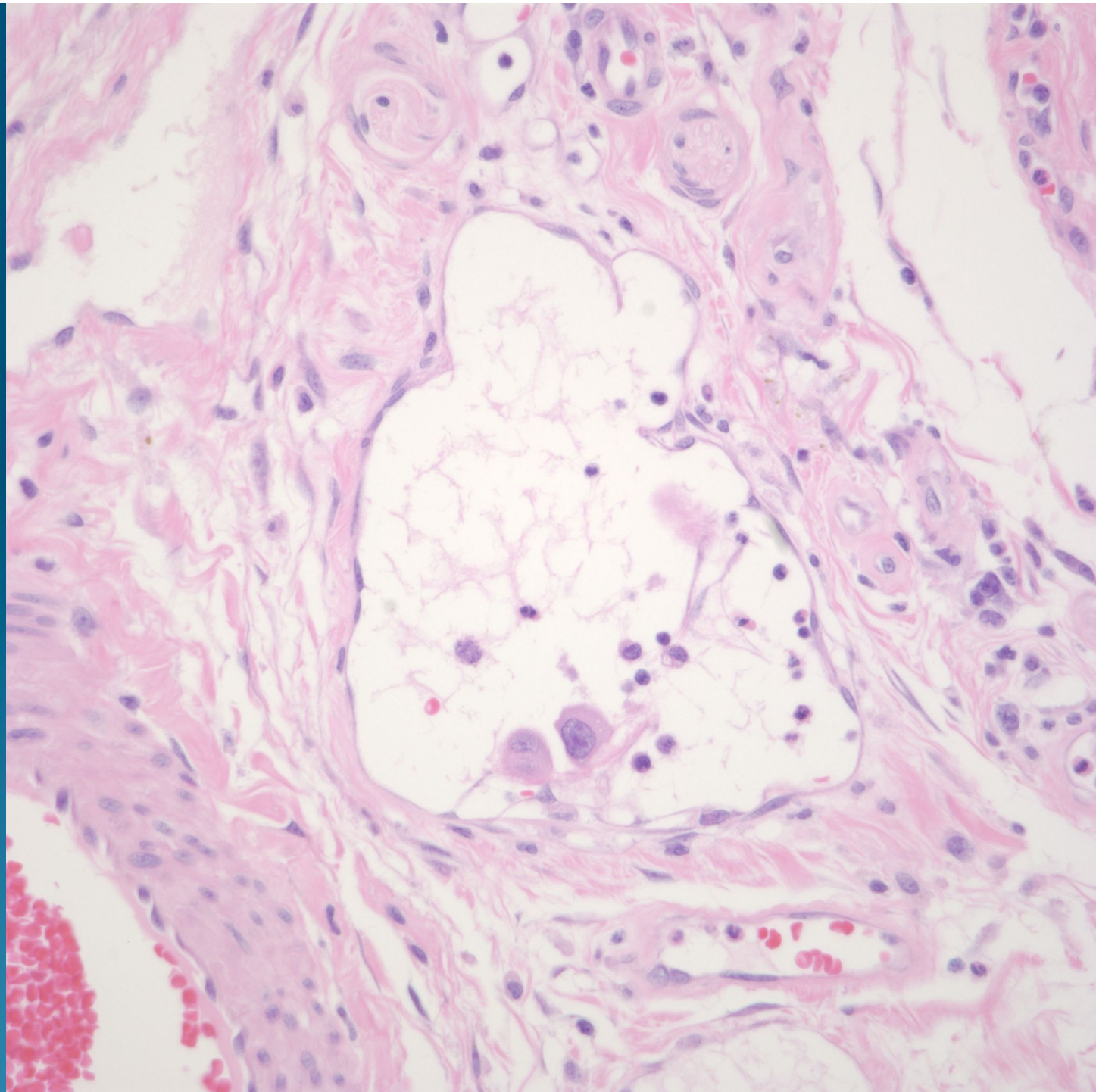


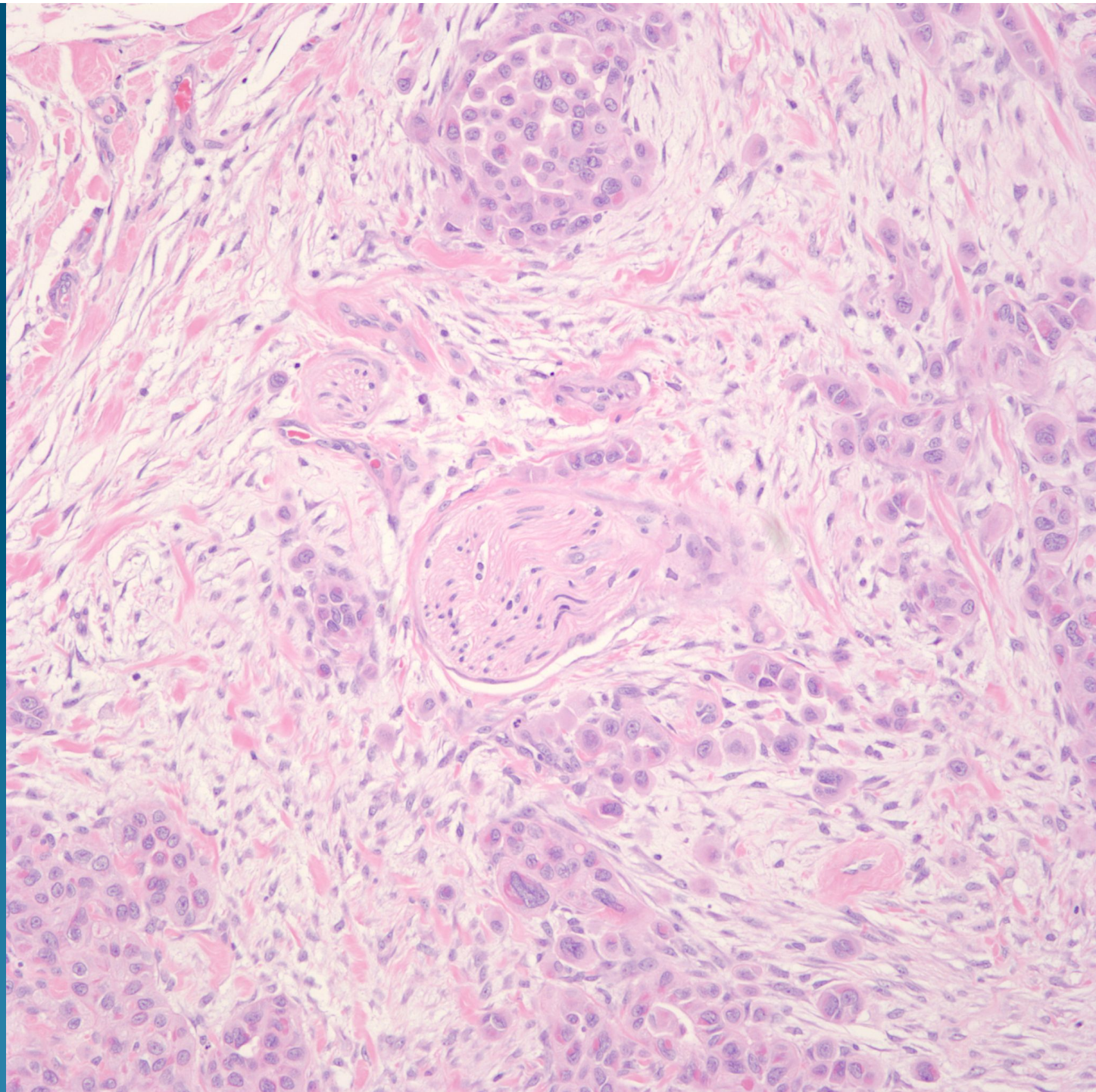












Invasive Squamous Cell Carcinoma,
Poorly Differentiated with
Acantholysis

Invasive into Parotid Gland
Lymphovascular and Perineural
Invasion+

Parotid
Gland

Invasive
SCCA

